# clinical Management Extra

# A Wolf in Sheep's Clothing: An Unusual Presentation of Diabetic Myonecrosis





1.5 Contact Hours

Harika Boinpally, MD • Research Volunteer • Department of Surgery • NYU Winthrop Hospital, Mineola, New York Raelina S. Howell, MD • Clinical Research Fellow • Department of Surgery • NYU Winthrop Hospital, Mineola, New York Joseph Mazzie, DO • Radiology Residency Program Director • Department of Radiology • NYU Winthrop Hospital, Mineola, New York

Eric Slone, MD • Attending Physician • Department of Surgery • NYU Winthrop Hospital, Mineola, New York

Jon S. Woods, MD • Clinical Research Fellow • Department of Surgery • NYU Winthrop Hospital, Mineola, New York Brian M. Gillette, PhD • Research Scientist • Department of Surgery • NYU Winthrop Hospital, Mineola, New York Michael Castellano, MD • Chief • Division of Wound Healing and Regeneration • NYU Winthrop Hospital, Mineola, New York

Scott Gorenstein, MD, FACEP • Clinical Director • Department of Surgery • NYU Winthrop Hospital, Mineola, New York

Dr Woods has disclosed a financial relationship with Organogenesis, Inc. This article has been reviewed, and all potential or actual conflicts have been resolved. The other authors, faculty, staff, and planners, including spouses/partners (if any), in any position to control the content of this CME activity have disclosed that they have no financial relationships with, or financial interests in, any commercial companies pertaining to this educational activity.

To earn CME credit, you must read the CME article and complete the quiz online, answering at least 13 of the 18 questions correctly.

This continuing educational activity will expire for physicians on August 31, 2019, and for nurses on September 4, 2020.

All tests are now online only; take the test at http://cme.lww.com for physicians and www.nursingcenter.com for nurses. Complete CE/CME information is on the last page of this article.

#### **GENERAL PURPOSE:**

To provide information about the diagnosis and treatment of diabetic myonecrosis (DMN).

#### TARGET AUDIENCE:

This continuing education activity is intended for physicians, physician assistants, nurse practitioners, and nurses with an interest in skin and wound care.

#### LEARNING OBJECTIVES/OUTCOMES:

After participating in this educational activity, the participant should be better able to:

- 1. Cite the incidence and symptomatology of diabetic myonecrosis.
- 2. Identify the diagnostic tests associated with DMN.
- 3. Summarize the evidence-based treatments for DMN.

# ABSTRACT

Diabetic myonecrosis is a rare complication of poorly controlled diabetes mellitus that presents similarly to many common conditions such as cellulitis, abscess, and fasciitis. Therefore, a high index of suspicion is required for diagnosis. Magnetic resonance imaging is the investigative test of choice. Treatment includes antiplatelet therapy, nonsteroidal anti-inflammatory agents, and glycemic control.

KEYWORDS: aseptic myonecrosis, cellulitis, diabetic myonecrosis, diabetic muscle infarction, diabetic complications, muscle necrosis, necrotizing soft tissue infections

ADV SKIN WOUND CARE 2018;31:394-8.

#### INTRODUCTION

Diabetic myonecrosis (DMN) is a spontaneous infarction of skeletal muscle and an acute complication of poorly controlled, long-standing diabetes mellitus (DM). This rare disease has fewer than 200 cases reported in the literature.<sup>1</sup> The presentation of DMN may mimic cellulitis, abscess, deep vein thrombosis (DVT), hematoma, pyomyositis, fasciitis, or malignancy;<sup>1,2</sup> overlapping symptomatology such as pain and erythema can easily lead to misdiagnosis. This report describes a case of DMN that was initially diagnosed and managed as cellulitis. Subsequent radiologic imaging led to the revised diagnosis of DMN.

# **CASE REPORT**

A 56-year-old white man with poorly controlled type 2 DM presented to the emergency department (ED) with right inner thigh pain that began 3 days prior to presentation. He initially attributed the symptoms to a pulled muscle; however, worsening pain, swelling, and redness prompted his visit to the ED. He denied any history of trauma, recent travel, prolonged immobilization, fever, or chills. His medical history was significant only for poorly controlled DM for the last 40 years.

In the ED, his blood pressure was elevated (151/92 mm Hg). On physical examination, the entire right medial thigh was noted to be edematous, erythematous, warm, and tender with no palpable crepitus. He was also noted to have an open, 3-cm grade 3 ulcer present over his right Achilles tendon, which he reported had been present for the last several months secondary to trauma from wearing new shoes. The right dorsalis pedis and posterior tibial pulses were 2+. Laboratory findings were significant for leukocytosis, 14,400/L; sodium, 132 mEq/L; blood glucose, 406 mg/dL; hemoglobin A1c, 10.9%; C-reactive protein, 114 mg/L; and erythrocyte sedimentation rate, 70 mm/h. In light of the physical examination and laboratory findings, the patient was admitted with a diagnosis of right medial thigh cellulitis and was started on cefazolin, insulin glargine, and insulin aspart with local wound care for the right heel ulcer.

A bilateral lower extremity venous duplex was performed and showed no evidence of a DVT. A computed tomography (CT) scan was then performed to evaluate for soft tissue infection and showed 2 fluid collections in the vastus medialis at the level of the mid to distal femur, reflecting a developing abscess versus myonecrosis (Figure 1). The CT also revealed nonspecific edema within the abductor magnus muscle and diffuse subcutaneous soft tissue edema without gas. Based on the radiologic findings, antibiotic coverage was broadened to vancomycin and meropenem. An ultrasound of the right thigh showed an amorphous, intramuscular, complex fluid collection within vastus medialis muscle. Magnetic resonance imaging (MRI) was then performed, which revealed a 13.2  $\times$  5.5  $\times$ 4.0-cm irregular area within the vastus medialis and adductor muscle groups with peripheral enhancement most consistent

#### Figure 1. COMPUTED TOMOGRAPHY OF THE RIGHT THIGH

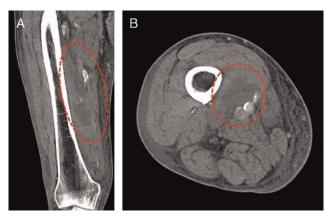

Coronal view (A) and transverse view (B) with red outline illustrating the areas of fluid collection in the vastus medialis.

395

ADVANCES IN SKIN & WOUND CARE · SEPTEMBER 2018 Copyright © 2018 Wolters Kluwer Health, Inc. All rights reserved.

with myonecrosis (Figure 2). Based on this information, superimposed infection was still a possible diagnosis. The patient was given enoxaparin for DVT prophylaxis during his admission. The patient was continued on antibiotics with subsequent clinical improvement and was discharged home with intravenous daptomycin and ertapenem, in addition to insulin and antihypertensive medication for newly diagnosed hypertension.

The patient was seen repeatedly in the wound care outpatient clinic for follow-up and reported resolving pain of his right thigh, with complete resolution 6 weeks after discharge from the hospital. The patient was also followed by the infectious disease department and completed a recommended 6-week course of minocycline. Repeat MRI was performed 1 month after discharge and showed resolving DMN (Figure 3). An additional MRI repeated 6 weeks later showed further resolution of the intramuscular fluid collection and a decrease in surrounding reactive edema (Figure 4).

#### DISCUSSION

Diabetic myonecrosis can occur in both types 1 and 2 DM, with mixed reports about which type is more prevalent.<sup>1,3</sup> The first reported DMN cases were 2 patients with DM who presented with painful, circumscribed, elongated swelling in the thigh that was initially thought to be tumors.<sup>4</sup> Biopsy revealed hemorrhagic necrosis surrounded by homogenous muscle fibers with regressive changes separated by wide edematous spaces.<sup>4</sup> A 2015 systematic review reported 126 cases published in English; 68 cases (54%) were females, and the mean age at DMN presentation in all patients was 44.6 years (range, 20–67 years).<sup>1</sup> Although short-term prognosis is good, long-term prognosis is poor because of underlying microvascular disease with a 2-year

#### Figure 2.

#### POSTCONTRAST MAGNETIC RESONANCE IMAGING OF THE RIGHT THIGH

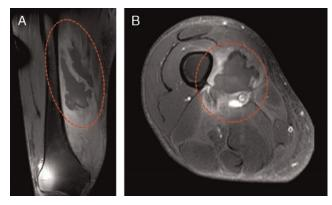

T1 fat-saturated coronal view (A) and cross-sectional view (B) with red outline illustrating the areas of fluid collection in the vastus medialis.

### Figure 3.

MAGNETIC RESONANCE IMAGING OF THE RIGHT THIGH

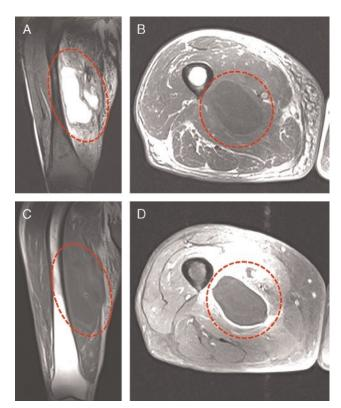

T2 fat-saturated coronal view (A), T1 axial view (B), T1 coronal view (C), and T1 contrast fat-saturated cross-sectional view (D) with red outline illustrating the areas of resolving fluid collections in the vastus medialis.

mortality of 10% and recurrence in approximately half of patients.<sup>2,5</sup> Of note, recurrence is typically at a different site.

The exact etiology of DMN is unknown.<sup>1</sup> However, it is thought to be associated with vasculopathy such as diabetic microangiopathy and atherosclerosis.<sup>1</sup> Arteriosclerosis obliterans is another possible contributor suggested by Chester and Banker.<sup>6</sup> Umpierrez et al<sup>7</sup> suggested vasculitis phenomenon associated with fibrinoid necrosis in these patients. Other theories include alteration in the coagulation fibrinolysis system.<sup>8</sup> Gargiulo et al<sup>9</sup> and Palmer and Greco<sup>10</sup> suggested antiphospholipid antibodies as causative factors. Galtier-Dereure et al<sup>11</sup> pointed to a high association of antiphospholipid antibodies in types 1 and 2 DM patients.

Diabetic myonecrosis usually presents as subacute to acute pain and swelling of the affected area, with or without accompanying induration and erythema. It is an atraumatic, noninfectious process, often with no systemic signs and symptoms of infection. However, an inflammatory reaction to muscle infarction may be present, and a few cases are described as having mild fever.<sup>1,3,7</sup> It also generally presents as unilateral muscle pain,

ADVANCES IN SKIN & WOUND CARE • VOL. 31 NO. 9 Copyright © 2018 Wolters Kluwer Health, Inc. All rights reserved.

# Figure 4. MAGNETIC RESONANCE IMAGING OF THE RIGHT THIGH

T2 fat saturated (A), T1 axial (B), T1 coronal (C), and contrast T1 fat-saturated (D) imaging with red outline illustrating the areas of fluid collection in the vastus medialis.

although bilateral involvement can occur.<sup>3</sup> The anterior thigh is the most commonly affected location (55%), followed by the calf and posterior thigh (15.3%), anterior upper extremities (5%), and posterior forearm (<5%). Within the thigh, the most commonly affected muscle groups are the quadriceps (65%), hip adductors (13%), hamstrings (8%), and hip flexors (2%).<sup>1</sup>

Radiographically, MRI, CT, and ultrasound are useful tools for diagnosis of DMN, and MRI is the test of choice.<sup>1</sup> Most often, MRI findings include loss of intermuscular septae, especially on T1-weighted images. T1-weighted images are characterized by tissues with high fat content appearing bright and fluid appearing dark. In DMN, T2 images show diffuse enlargement of involved muscle, subcutaneous edema, and hyperintense muscle. On T2-weighted MRI images, fluid-filled compartments appear bright, and tissues with high fat content appear dark.<sup>2,12</sup>

Ultrasound and CT can assist in differentiating between diagnoses that may present in a similar fashion. Ultrasound can be used to diagnose intramuscular hematoma, venous thrombosis, and intramuscular abscess.<sup>13</sup> A CT scan can identify localized abscess, tumor, and bone destruction and may demonstrate muscle swelling.<sup>14</sup> Ultrasound in DMN usually has nonspecific findings of hypoechoic regions (regions less reflective of sound waves that appear darker than neighboring structures). Internal linear structures (lines) coursing through these regions represent muscle fibers, and there is an absence of fluid motion with pressure from the transducer.<sup>15</sup> In contrast, abscesses on ultrasound are typically seen as anechoic (regions that do not reflect sound waves at all and appear black on ultrasound) or hypoechoic, with posterior acoustic enhancement (regions that appear lighter than surrounding structures and are usually present behind a structure that does not transmit sound waves), and possibly have intrinsic motion of fluid with pressure from the transducer.<sup>15</sup>

Patients with DMN typically have a history of uncontrolled DM and present with pain but do not usually have signs or symptoms of sepsis. However, in DMN, imaging will not reveal a wellcircumscribed fluid collection as with an abscess.

Laboratory values, such as white blood cell count, creatinine phosphokinase, and inflammatory markers (eg, erythrocyte sedimentation rate, C-reactive protein), are considered nonspecific as they can range from normal to elevated in DMN patients.<sup>1</sup> One review included a discussion of laboratory values obtained for DMN patients and noted that inflammatory markers were elevated in most cases but found no consistency in diagnostic usefulness.<sup>1</sup>

Muscle biopsy is reserved for atypical patients with an unclear diagnosis after radiologic imaging. The main pathologic findings of biopsies are muscle necrosis and edema.<sup>1</sup> Biopsies are usually avoided because of the risk of infection and poor wound healing.<sup>1</sup> When a biopsy is performed, MRI guidance should be used for its ability to localize the lesion.<sup>12</sup>

Management options for DMN include a conservative approach with bed rest, antiplatelet therapy, and nonsteroidal anti-inflammatory drugs (NSAIDs),16 which counteract the endothelial damage, platelet-associated imbalance, and inflammatory reactions that create the prothrombotic state of DMN.<sup>1</sup> However, tight glycemic control is the mainstay of the treatment.<sup>17</sup> In contrast with the aggressive management of cellulitis and necrotizing soft tissue infections, early recognition of DMN avoids antibiotic use in the absence of superimposed infections, surgery, and biopsy.<sup>1,16</sup> Surgery and biopsy prolong recovery time, whereas NSAIDs decrease recurrence.<sup>1</sup> The recurrence risk associated with surgery is 50%, and the mean time to resolution with biopsy is 60.8 days compared with 29.5 days without biopsy.<sup>1</sup>

# **CONCLUSIONS**

Diabetic myonecrosis is an uncommon complication of poorly controlled, long-standing DM that can present in a similar



fashion to many other diagnoses such as cellulitis, abscess, DVT, hematoma, pyomyositis, fasciitis, and malignancy. Therefore, a high index of suspicion is required by providers for prompt and accurate diagnosis. Magnetic resonance imaging is the diagnostic test of choice, and treatment includes bed rest, antiplatelet therapy, NSAIDs, and, most importantly, tight glycemic control. As illustrated in the case presentation, early diagnosis can help prevent unnecessary surgical intervention. Diagnostic acuity can also eliminate unwarranted use of antibiotics. Future studies, possibly using animal-based models, are needed to further delineate the exact cause of DMN in order to improve awareness and prevention.

# **PRACTICE PEARLS**

REFERENCES

• Diabetic myonecrosis is an uncommon complication of poorly controlled DM. The etiology is unknown but is thought to be associated with vasculopathy.

• A high index of suspicion is required because DMN presents in a similar fashion to cellulitis, abscess, DVT, and hematoma.

- Magnetic resonance imaging is the diagnostic test of choice.
- Treatment includes bed rest, antiplatelet therapy, NSAIDs, and glycemic control.

• Antibiotics and surgical intervention are not indicated as treatment options. Operative management has been shown to double the time to healing.

1. Horton WB, Taylor JS, Ragland TJ, Subauste AR. Diabetic muscle infarction: a systematic

- Khanna HK, Stevens AC. Diabetic myonecrosis: a rare complication of diabetes mellitus mimicking deep vein thrombosis. Am J Case Rep 2017;18:38-41.
- Trujillo-Santos AJ. Diabetic muscle infarction: an underdiagnosed complication of long-standing diabetes. Diabetes Care 2003;26(1):211-5.
- Angervall L, Stener B. Tumoriform focal muscular degeneration in two diabetic patients. Diabetologia 1965;1(1):39-42.
- Kapur S, McKendry RJ. Treatment and outcomes of diabetic muscle infarction. J Clin Rheumatol 2005;11(1):8-12.
- Chester CS, Banker BQ. Focal infarction of muscle in diabetics. Diabetes Care 1986;9(6): 623-30.
- Umpierrez GE, Stiles RG, Kleinbart J, Krendel DA, Watts NB. Diabetic muscle infarction. Am J Med 1996;101(3):245-50.
- Bjornskov EK, Carry MR, Katz FH, Lefkowitz J, Ringel SP. Diabetic muscle infarction: a new perspective on pathogenesis and management. Neuromuscul Disord 1995;5(1): 39-45.
- Gargiulo P, Schiaffini R, Bosco D, et al. Diabetic microangiopathy: lupus anticoagulant dependent thrombotic tendency in type 1 (insulin-dependent) diabetes mellitus. Diabetic Med 1997;14(2):132-7.
- Palmer GW, Greco TP. Diabetic thigh muscle infarction in association with antiphospholipid antibodies. Semin Arthritis Rheum 2001;30(4):272-80.
- Galtier-Dereure F, Biron C, Vies M, Bourgeois V, Schved JF, Bringer J. Vascular complications of diabetes mellitus: what role for phospholipid-binding antibodies? Lupus 1998;7(7):469-74.
- Jelinek J, Murphey M, Aboulafia A, Dussault R, Kaplan P, Snearly W. Muscle infarction in patients with diabetes mellitus: MR imaging findings. Radiology 1999; 211(1):241-7.
- Toprak H, Kiliç E, Kocakoç E, Ozgocmen S, Serter A. Ultrasound and Doppler US in evaluation of superficial soft-tissue lesions. J Clin Imaging Sci 2014;4(1):12.
- Subhawong TK, Fishman EK, Swart JE, Carrino JA, Attar S, Fayad LM. Soft-tissue masses and masslike conditions: what does CT add to diagnosis and management? AJR Am J Roentgenol 2010;194(6):1559-67.
- Delaney-Sathy LO, Fessell DP, Jacobson JA, Hayes CW. Sonography of diabetic muscle infarction with MR imaging, CT, and pathologic correlation. AJR Am J Roentgenol 2000; 174(1):165-9.
- Mukherjee S, Aggarwal A, Rastogi A, et al. Spontaneous diabetic myonecrosis: report of four cases from a tertiary care institute. Endocrinol Diabetes Metab Case Rep 2015; 2015:150003.
- Cumberledge J, Kumar B, Rudy D. Risking life and limb: a case of spontaneous diabetic muscle infarction (diabetic myonecrosis). J Gen Intern Med 2016;31(6):696-8.

For more than 142 additional continuing education articles related to Skin and Wound Care topics, go to NursingCenter.com/CE.

# **CE** CONNECTION

#### CONTINUING MEDICAL EDUCATION INFORMATION FOR PHYSICIANS

review. BMJ Open Diabetes Res Care 2015;3(1):e000082.

Lippincott Continuing Medical Education Institute, Inc., is accredited by the Accreditation Council for Continuing Medical Education to provide continuing medical education for physicians.

Lippincott Continuing Medical Education Institute, Inc., designates this journal-based CME activity for a maximum of 1 AMA PRA Category 1 Credit<sup>TM</sup>. Physicians should claim only the credit commensurate with the extent of their participation in the activity.

#### PROVIDER ACCREDITATION INFORMATION FOR NURSES

Lippincott Professional Development will award 1.5 contact hours for this continuing nursing education activity.

LPD is accredited as a provider of continuing nursing education by the American Nurses Credentialing Center's Commission on Accreditation.

This activity is also provider approved by the California Board of Registered Nursing, Provider Number CEP 11749 for 1.5 contact hours. LWW is also an approved provider by the District of Columbia, Georgia, and Florida CE Broker #50-1223.

#### OTHER HEALTH PROFESSIONALS

This activity provides ANCC credit for nurses and AMA PRA Category 1 Credit<sup>TM</sup> for MDs and

DOs only. All other healthcare professionals participating in this activity will receive a certificate of participation that may be useful to your individual profession's CE requirements.

#### CONTINUING EDUCATION INSTRUCTIONS

- Read the article beginning on page 394. For nurses who wish to take the test for CE contact hours, visit http://nursing.ceconnection.com. For physicians who wish to take the test for CME credit, visit http://cme.lww.com. Under the Journal option, select Advances in Skin and Wound Care and click on the title of the CE activity.
- You will need to register your personal CE Planner account before taking online tests. Your planner will keep track of all your Professional Development online CE activities for you.
- There is only one correct answer for each question. A passing score for this test is 13 correct
  answers. If you pass, you can print your certificate of earned contact hours or credit and access
  the answer key. Nurses who fail have the option of taking the test again at no additional cost. Only the
  first entry sent by physicians will be accepted for credit.

Registration Deadline: September 4, 2020 (nurses); August 31, 2019 (physicians).

#### PAYMENT

The registration fee for this test is \$17.95 for nurses; \$22.00 for physicians.

ADVANCES IN SKIN & WOUND CARE • VOL. 31 NO. 9 398 Copyright © 2018 Wolters Kluwer Health, Inc. All rights reserved.